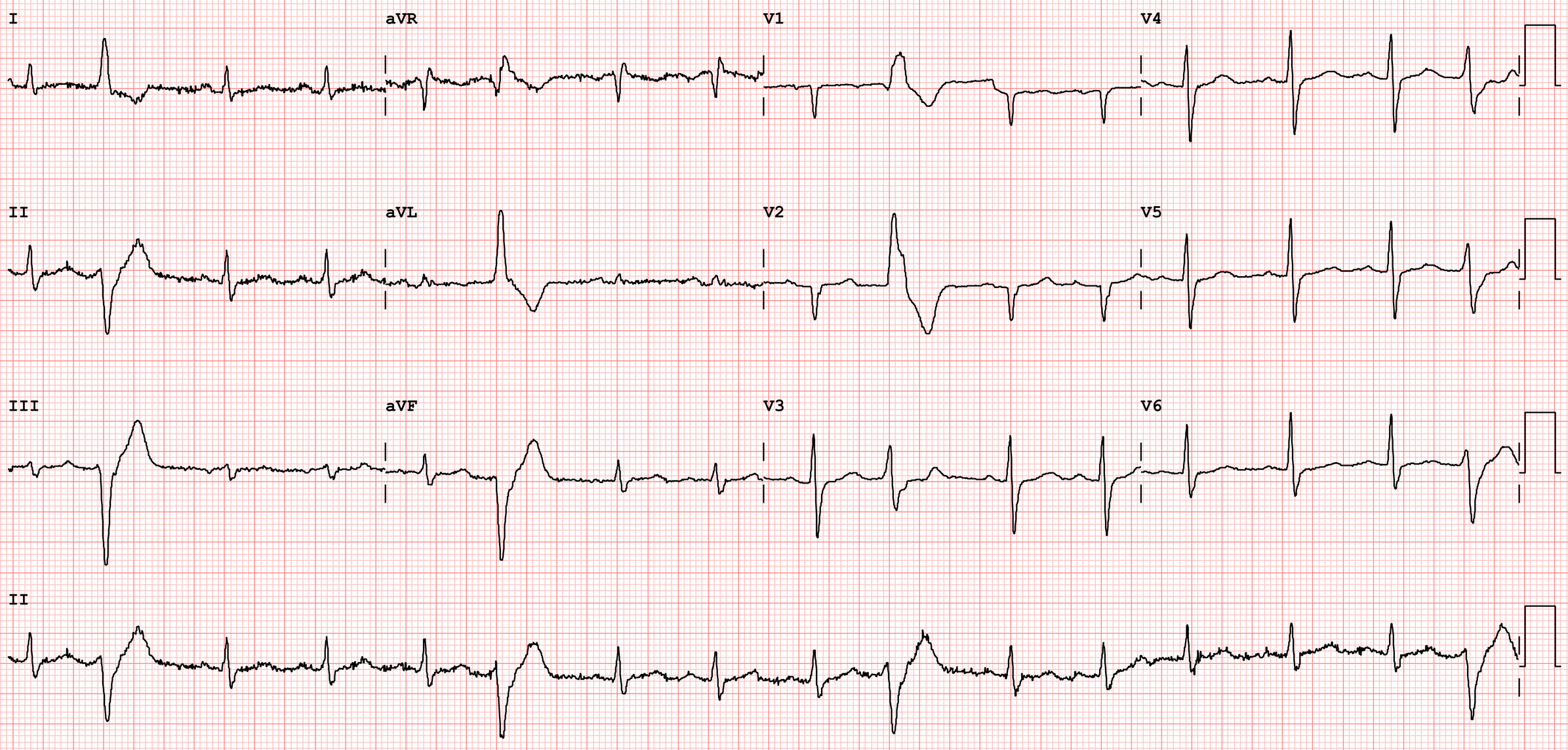
KUPPA VIMALA 19/08/2024 10:04:44

64 Years Female SRINIVASA HEART CENTRE,HNK,WGL.

Rate	93	. SINUS RHYTHM	normal P axis, V-rate 50- 99
RR	645	. MULTIPLE PREMATURE COMPLEXES, VENT & SUPRAVEN	V and SV complexes w/ short R-R
PR	165	. ANTEROSEPTAL INFARCT, OLD	Q >40mS, V1-V2
QRSD	104		
QT	369		
QTcB	459		
QTcF	427		
--AXIS--			
P	5		
QRS	5		
T	64		

- ABNORMAL ECG -

12 Lead; Standard Placement Unconfirmed Diagnosis



Device: Speed: 25 mm/sec Limb: 10 mm/mV Chest: 10.0 mm/mV F 60~ 0.15-150 Hz 100B CL P?